Gingival Biotype on Aesthetic Implant Zone: A Review

Arathi Anil, Arun KV*, Biju Balakrishnan, Rajesh Vyloppillil, Maya Rajan Peter, and Reshma Suresh

Amrita School of Dentistry, Department of Periodontics, India

Abstract

In the anterior region, dental implant treatment necessitates not only functional but also good aesthetic outcome. The gingival structure between the implant restoration and the neighboring natural dentition should be in harmony, balance, and continuity. In restoration and regenerative therapy gingival biotype plays an important part. Therefore, the identification of periodontal biotypes is important in clinical practice. This article focuses on the general characteristics of gingival biotypes associated with aesthetic.

Keywords: Dental implant; Gingiva; Soft tissue biotype; Aesthetic dentistry.

Introduction

Anterior maxillary dental Implants are today considered as a feasible treatment option to replace missing teeth both for aesthetics and function. The deep-rooted success of aesthetic restoration depends on number of factors, including the gingival biotype, structure, and the position of the teeth in front. The morphology of the gingiva is crucial in the treatment of periodontitis, a vital effect on the aesthetic result in the end (1). Hence, when planning the treatment, it's critical to understand the variations in gingival tissue morphology (2). A variety of gingival biotypes have different responses to inflammatory, restorative, traumatic, along with dysfunctional habits.

In oral cavity, esthetic zone is considered from canine to first and second premolar region. Thus, implant placement in aesthetic zone is often more complex and challenging than in other area of dental arch. Immediate implantation in the cosmetic zone and restoration of single implants has several benefits, such as a lower overall chair time, reduced surgical intervention. Patient satisfaction has improved as a result of less stressful surgery. This therapeutic procedure, on the other hand, has the following inherent drawbacks like difficulty to achieve stability, and substantial probability of implant failure, the necessity of soft and hard tissue levels grafting (2).

The Characteristics of Gingival Biotypes

The width of the gingiva in the faciopalatal dimension determines gingival biotype. It has a major impact on restorative,

Submitted: 24 November 2023 | Accepted: 27 December 2023 | Published: 29 December 2023

*Corresponding author: Arun KV, Department of Periodontics, Amrita School of Dentistry, Kochi, India

Copyright: © 2023 Anil A, et al. This is an open-access article distributed under the terms of the Creative Commons Attribution License, which permits unrestricted use, distribution, and reproduction in any medium, provided the original author and source are credited.

Citation: Anil A, Arun KV, Balakrishnan B, Rajesh V, Maya Rajan P, et al. (2023) Gingival Biotype on Aesthetic Implant Zone: A Review. SM J Clin Med 3: 7.

regenerative, and implant therapy outcomes. Gingival biotypes can be classified as follows in Table 1 (3). Some of the characteristics and disease response with pocket formation and infrabony defect, soft tissue is flat and bony layout, a denser and more granulation tissue soft tissue curtain, a big quantity of connected masticatory mucosa, resistance to acute stress, disease response with pocket development and infrabony defect, and a significant amount of attached masticatory mucosa). The teeth are also squarer in form, with flatter posterior cusps. Facially and incisogingivally, the contact regions of neighbouring teeth are greater. Gingival biotypes with thin gingiva are fragile, transparent and heavily scalloped. Soft tissues appear soft and brittle with a minimum of gingival adhesion. The bone underneath is the thin or a minimum of bone above the labial root, and fenestration and dehiscence may be present (4).

Patients having a biotype that is thin scalloped are regarded at risk because they've got a lower rate of soft tissue response after surgery and/or repair. Teeth are more triangular than scalloped biotypes and has a steep posterior tip (5). The contact surface of adjacent teeth is small on the lingual and gingival margins of the face, towards one-third incisal or occlusal gingival thickness can affect medication outcomes due to differences in blood supply to the underlying bone's, sensitivity to absorption (6). It is more frequent to take place in patients with thin biotypes, and the postextraction process of remodelling makes alveolar resorption in the apical and gingival instructions are more dramatic (7). Nontraumatic removal and alveolar preservation is a term that refers to the preservation of the alveolar plate when the location is being used for implantation (8).

Methods for Determining Gingival Biotype

To quantify tissue thickness, a variety of invasive and non-invasive approaches have been developed. The visual examination direct methods include transgingival probing, endodontic reamers and files, probe transparency (TRAN), ultrasonic methods, and a cone-beam computed tomography (CBCT) scan are some of these options listed in Table 2.

Gingiva is visually assessed and evaluated based on its overall look during a visual examination. Benefits include: The extent of soft tissue cannot be measured using this procedure, which

JSM Central

AUTHORS			CLASSIFICATION
Ochsenbein and Ross (1969)	Scalloped and thin		Flat and thick
Claffey and Shanley (1986)	Thick ≥2 mm		Thin <1.5 mm
Seibert and Lindhe (1989)	Thick ≥2 mm		Thin <1.5 mm
Becker et al.(1997)(distance between interproximal and midfacial level of alveolar bone)	Flat :2.1mm	Scalloped:2.8mm	Pronounced scalloped :4.1 mm
Muller and Eger (1997)	Normal: normal tooth dimension (TD) of 11 and 12, normal width of keratinized tissue (KT) and gingival thickness (GT)	Thick: quadratic shape of 11 and 12, wide KT and thick GT	Thin: quadratic shape of 11 and 12, narrow KT, normal GT
Muller et al.(2000)	Thin: slender TD, narrow width of KT and thin GT	Thin: slender TD, normal KT and thin GT	Thick: quadratic shape TD, wide KT and thick GT
Kois (1996)	Normal (crestal bone level is 3 mm apical to the cementoenamel junction, CEJ)	High (crestal bone level is,3mm apical to CEJ	Low (crestal bone level is >3 mm apical to the CEJ
Aimetti et al.(2008)	Thin <mm< td=""><td></td><td>Thick flat > 1mm</td></mm<>		Thick flat > 1mm
Fu et al.(2010)	Thick: probe not seen through gingiva		Thin: probe seen through gingiva
Kan et al.(2010)	Thick >1mm		Thin ≤1 mm
Egreja et al.(2012)	Thick >1mm		Thin ≤1 mm

is simple and non-invasive. Due to a substantial inter examiner variation, accuracy is low (9).

Presurgical Oral Examination

The following should be covered in a comprehensive oral evaluation prior to surgery (10).

Quality and quantity of bone: The facial expression and labial position, and the grin can all be considerably influenced by the contour ,thickness, height, of the facial alveolar plate (11). The alveolar plate's architecture varies greatly from one individual to another (12). It takes bone with a bucco-lingual diameter of 6 mm and a mesio-distal dimension of 5-6 mm to support the dwelling of a conventional 3.75-4 mm implant. Implant angulation affects the facial alveolar plate's height and thickness. A broad, flat bone in the face that supports soft tissue in an abnormally more coronal position is connected to a lingual tilting of an implant. A thin, scalloped face alveolar bone that is frequently found in an apical position is linked to a labial implant inclination. The facial alveolar plate may need to be expanded both vertically and horizontally following implant insertion. For the overtime maintaining soft tissue height, this is crucial (13-15). The root positions of nearby teeth may contribute to boundaries in bone amount in the mesio-distal dimension. The required room for implant implantation may be created through orthodontic movement used to alter the position of the root. A smaller horizontal separation between teeth and an adjacent implant may negatively impact the level of bone on the tooth side(14).

Dental morphology

The anterior aesthetic area around the mouth is where this relationship between tooth form and periodontal biotype is most obvious. The tooth's triangular form is connected to a narrow periodontium with scallops (Biotype I). The interproximal contact area of this biotype is connected to a long, thin papilla, and it is situated in the crown's coronal third. The tooth's connection to a thick, flat periodontium is square in shape (Biotype II)(2). A short, wide papilla is supported by the interproximal contact area, which is situated in the middle third of the crown (5).

Occlusion and occlusal forces: The linked bone density and thickness indicate the orientation, magnitude, and time of masticatory stresses on implants. The facial alveolar plate's width and height appear to be negatively correlated with the angular implant forces. To focus as much of the masticatory forces as

JSM Central

Technique		Advantages	Disadvantages	
Visual examination	Gingiva is examined visually and evaluated on the basis of its general appearance	Simple and noninvasive	The degree of tissue thickness cannot be assessed by this method. Low accuracy due to a high interexaminer variation ¹⁷	
Direct methods a. Transgingival probing	Thickness determined with a periodontal probe. Thick > 1.5 mm Thin < 1.5 mm	Simple and inexpensive	Invasive nature; requires adminis- tration of local anesthesia ¹⁸	
b. Endodontic reamers, files	Gingiva is first anesthe- tized and pierced perpen- dicular to a point lying in the center of gingival margin and mucogingival junction. Endodontic reamer/file with a rubber stop are usually used. The measurement is recorded against a digital caliper	Precise measurement	Invasive in nature; could lead to an increase in local volume and patient discomfort due to local anesthesia administration ¹⁹	
c. Probe transparency method (TRAN)	Sulcus sampling done on the midfacial aspect of the tooth Probe visible: thin Probe not visible: thick	Good accuracy, simple, rapid, and minimally invasive ¹¹		
Ultrasonic method	An ultrasonic device with an attached sensitive thin probe is used. It utilizes pulse echo to determine the thickness of biotype	Precise measurement, digital display, eliminates interexaminer variability, and is noninvasive	Less feasible due to high cost of equipment and availability is limited ²⁰	
Cone beam computed tomography (CBCT)	Thickness of both hard and soft tissues can be visualized and measured	Highly accurate results; no interexam- iner variability	Exposure to radiation and increased costs for patients ²¹	

Table 2 Different techniques available for the assessment of gingival biotype.

	PICI (New Index)	ICAI	PES/WES
Criteria of the peri- implant mucosa (pink esthetic)	Papillae Zenith Root Convexity	Labial margin Papillae Contour of the labial	Mesial papilla Distal papilla Facial curvature
		surface Color and surface	Level of facial mucosa Root convexity and color
Criteria of the implant crown (white esthetic)	Shape Colour Characterization	Width Length Labial convexity Color/translucency Surface	Tooth form Outline/volume color (hue/value) surface texture translucency and characterization
Subjective overall criteria	Crown Mucosa Overall (crown and mucosa)	None	None
Reference tooth	Contralateral tooth	Contralateral and adjacent tooth	Contralateral tooth
Scores per criteria	100-mm visual analogue scale	0 (No deviation) 1 (Small deviation) 5 (Large deviation)	2 (No deviation) 1 (Small deviation) 0 (Large deviation)
Overall score	0–600 points	0-45 Points	0–20 Points
Threshold of clinical acceptability	>360 points	<5 points	>12 Points
Calculation to percentage scale	0 points = 0% 300 points = 50% 600 points = 100%	0 Points = 100% 2.5 Points = 50% 5 Points = 0%	0 Points = 0 % 10 Points = 50% 20 Points = 100%

possible on an implant's longitudinal shaft, occlusal correction may be necessary in order to achieve a favourable prognosis (16). To determine if an implant restoration would be in compliance with the demands of proper phonetics and occlusion, prosthodontic treatment planning is frequently necessary.

Adjacent periodontium: Nearby periodontally healthy teeth's cemento-enamel junction and the crown-abutment junction mainly line up (17–19). The consequences of significantly reduced periodontium around teeth next to implants are (I) more substantial clinical implant crown and (ii) diminished papilla size or absence. To enable the restoration to blend with a natural

profile, a conventional 3.75- or 4-mm-diameter implant should be positioned 3- 4 mm apical to the buccal soft tissue level of the neighbouring teeth. To provide allows a progressive change from the implant platform's 4-mm diameter to the crown's 7-8mm size at the gingival edge, a vertical distance of 3-4 mm is required. If a maxillary lateral incisor needs to be replaced, the implant can be placed more coronally since there is less space needed for transition because the typical crown diameter at the gingival level is about 5 mm.

Lip position, lip mobility and smile line: The main anatomical aspect of the lips is their vermilion border, or the redness around the mouth. The vertical groove on the middle top lip, where the Vermilion-skin interface is most clearly marked, is referred to as the philtrum. The centre Vermilion beneath the philtrum is filled out by a clearly pronounced upper-lip tubercle. The site of the implants, the peri implant architecture, and the dental architecture all have a considerable impact on the tonus, form, and tubercle of the Vermilion, as well as the philtrum (20). In comparison to the maxilla, the mandible has less of a demand for an aesthetic result, allowing the dentist to place more of an emphasis on long-term implant health than on aesthetics.

Texture, volume, colour, and structure of soft tissue: The oral mucosa normally consists of a coral-pink masticatory mucosa and a glossy red alveolar mucosa (21). Collagen fibres make up the moveable alveolar mucosa loosely, and the epithelium is lacking rete pegs, nonkeratinized, and is thin. The masticatory mucosa's epithelium, in contrast, is immovable, thick, keratinized, and made of dense, well-organized collagen fibres. The masticatory mucosa is stippled, robust, and securely linked to the periosteum, making it resistant to thermal, chemical, and physical stress (22). The upper lip's contour is often parallel to the gingival border of the maxillary teeth. The canines and central incisors of the maxilla share a mucosal margin that is equal in height. In comparison to the canine and central incisor, the mucosal border of the maxillary lateral incisor is 0.5-1.0 mm more coronal. When someone smiles normally, the labial tone and location cause to be visible: 75–100% of the maxillary anterior teeth and any associated soft tissue (20).

Tissue Reaction to Therapy: Tissue biotypes are a major factor influencing the outcome of aesthetic treatment. The findings show that inflammation, trauma, and surgery affect these two tissue biotypes injury in different ways. Thick bone plates linked with thick biotypes respond differently to extraction than thin bone plates associated with thin biotypes. Thick biotypes minimize atrophy of the coat of arms after extraction (23).

However, extraction-induced trauma can result in fractures of thin biotype, labial apical and lingual plates and traumatic ridge resorption sides. Bone and gingival tissues differ between biotypes of thick and thin tissue, and these differences have a substantial influence on Preparation of the position of the implant and the treatment preparing the width of the gingival and bone uniformity of the apex and soft tissue is instantly tied to tissue (24). To build an aesthetics each prosthesis not to mention matches size, shape, and location, and colour of the next tooth, but also the soft tissue all over the tooth implant and the surrounding gingiva and mucosa, resulting in an aesthetically acceptable replacement to establish compatibility. It also aids in the preservation of bone structure. To achieve the best aesthetic effects, enhancement of both soft and rigid tissues should be done at the same time, performed in addition to implantation (25).

Indices: The ICAI, PES/WES, and a novel index called the "Peri-Implant and Crown Index (PICI)," which the authors had developed, were all approved and employed in Table 3. The PES/WES (pink aesthetic score/white aesthetic score) criteria, which include five white and five pink parameters, were utilised

to compare the pink (PES) and white (WES) of single implant reconstructions to the contralateral tooth.

The ICAI was also utilised to compare the pink and white aesthetics reconstructions with a single implant to those of neighbouring and contralateral teeth. Table 3 lists the four pink and five white criteria that were evaluated and rated.

Finally, the new PICI was developed for this study in order to compare the pink and white aesthetic qualities to the appearance of the contralateral tooth using visual analogue scales. Three pink, white, and subjective total criteria make up the PICI (Table 3). The extreme left of the visual analogue scale for pink and white aesthetics suggests that the implant restoration will be totally different from the contralateral tooth while the right indicates that the crown of the implant will be similar to the tooth in contralateral side (26).

CEI (Criteria for Esthetic Index) for Implant-Supportedanterior Maxillary Restorations

The suggested CEI (Criteria for Esthetic Index) is summarised in Table 4. Index). The soft tissue index (S), predictive index (P), and implant-supported restoration index (ISR) make up this aesthetic index (R). Specific criteria within each area were assessed and rated as adequate (rating 20%), compromised (rating 10%), or poor (rating 0%).

Soft tissue shape, colour and texture alterations, vertical deficiency, and mesial and distal papillae appearance are all characteristics of the S that have been previously identified. The P evaluated the proximal and horizontal contour inadequacy, gingival tissue biotype, implant apico-coronal location, and distal interproximal bone height are all factors to consider.

A periodontal probe was used to calculate from the dental implant's centre to an imagined line drawn on the buccal bone flange surrounding teeth to determine the horizontal contour defect. Appropriate, compromised, and poor grades were determined as distances of 0, 1 to 3, and >3 mm, respectively.

The R looked at the Colour and translucency of implantsupported restorations, surface roughness and ridges, implant/ crown incisal edge position, Table 1 shows, for each grade there is a variance in parameter ratings. Appropriate, compromised, or inadequate crown width/length ratios were determined as 0.85,0.85 to 1.0,>1.0.

Each of the indices' components (S, P, and R) is portrayed separately to make the CEI more useful. As previously stated, each component comprised of five distinct characteristics that were classified as adequate (20%), compromised (10%), or poor (10%). (0 percent)(27).

Clinical Significance: When planning treatment, soft tissue biotypes should be considered because they have an impact on the final therapy outcome. The thickness and contour of the soft tissue are crucial diagnostic criteria that alter the cosmetic result of implant repair. The long-term stability of the implant and the gingival margin around the adjacent tooth depends on the proper facial bone height and thickness (Table 5)(28).

	Rating and Evaluation Grades of Parameter Variations			
Index and Parameters	Adequate (20%)	Compromised (10%)	Deficient (0%)	
S				
I: soft tissue contour variations	No	<2 mm	≥2 mm	
2: soft tissue vertical deficiency	No	I to 2 mm	>2 mm	
3: soft tissue color and texture variations	No	Moderate	Obvious	
4: mesial papillae appearance	Complete fill	Partial fill	None	
5: distal papillae appearance	Complete fill	Partial fill	None	
General rating and evaluation grade	100%	60% to 90%	<50%	
P				
I: mesial interproximal bone height	<5 mm	5 to 7 mm	>7 mm	
2: distal interproximal bone height	<5 mm	5 to 7 mm	>7 mm	
3: gingival tissue biotype	>2 mm	I to 2 mm	<1 mm	
4: implant apico-coronal position	1.5 to 3 mm	>3 to 5 mm	>5 mm	
5: horizontal contour deficiency	No	I to 3 mm	>3 mm	
General rating and evaluation grade	100%	60% to 90%	<50%	
R				
I: color and translucency	No	Moderate	Obvious	
2: labial convexity in the abutment/implant junction	No	<1 mm	<2 mm	
3: implant/crown incisal edge position	No	±1 mm	±2 mm	
4: crown width/length ratio	<0.85	0.85 to 1.0	>1.0	
5: surface roughness and ridges	No	Moderate	Obvious	
General rating and evaluation grade	100%	60% to 90%	<50%	

Table 4 CEI for an Anterior Maxillary Implant- supported restoration S, P and R Assessment Ratings and Evaluation Grades.

THICK BIOTYPE

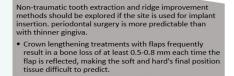

After surgery, excessive gingival recession can occur. As a result, at least a 6-month healing interval is recommended before placing the final restoration in the frontal region.

THIN BIOTYPE

- soft tissue transplant to enhance the thickness of the keratinized tissue
- Limited gingival recession was observed with thicker biotypes after regenerative periodontal intervention than with thinner biotypes.
- For route coverage procedures, it is recommended that the thickness of the flap be 0.8-1.2 mm for probable occurrences

Table 5 Treatment for thick and thin gingival biotype.

Biotype and Immediate Implant Placement: Wohrle first reported on the Immediate implantation and provisionalization technique in the aesthetic zone. It has since been used in a number of studies and has proven to have the ability of effective high-success/survival therapy rates and gingival health that is stable in structure. The width of the keratinized gingiva in the central buccal part of the socket should be at least 2 mm, and the biotype of the gingiva should be thick (more than 2 mm). To be able to maintain the stability in the primary implant, the apical bone behind the extraction socket must be at least 4 mm.

The tips among the interdental contact and the most coronal papillae should be the mesial and distal papillae. The gap between the extraction socket's face bone and the implant should be at least 2 mm to keep the soft tissue profile of the implant for ideal aesthetics. The most difficult goal of implant treatment in the aesthetic field is to achieve Stability of soft and rigid tissues throughout time. Retraction of the mucosa in the central face is one among the most popular problems after a quick implantation.

The anatomical factors associated with the retraction of the central face after the gingival biotype and the keratinized mucosal width are two factors that influence rapid implantation. When implants were implanted in individuals with thin gingival biotypes and keratinized mucosa less than 2 mm broad, there was more recession. Despite simultaneous bone management, 8.3% of sockets with narrow V-shaped facial bone defects larger than 3 mm observed central facial recession after immediate implantation and provisionalization, larger than 1.5 mm after a year (29).

Limitations

Psychological factors: While helping to restore oral function and attractiveness, implant dentistry can occasionally fall short of exceedingly high patient expectations. It is critical to realise that not every patient receives a flawless treatment result from dental implants. It is occasionally possible to achieve equivalent or even better aesthetic outcomes by replacing anterior teeth with resin-bonded restorations or traditional fixed partial dentures. In order to avoid exaggerated expectations and misconceptions, proper patient-dentist communication and documentation are required (30,31).

Health vs. esthetics: The most successful objective of periimplant interference is to diminish and reduce morbidity, such as mucosal inflammation and peri-implantitis. While dental implants elevates a poor aesthetic outlook, which may hinder people and adversely affect sociability, lifestyle, and performance, this is not the main goal of these procedures (32,33). The health status surrounding teeth and dental implants is influenced by the

う

interplay between prospective pathogens and the immunological reaction of the host. It is believed that local host-parasite interactions are influenced by the composition and design of dental implants. The aspects of layout of implant that influence the elevation of soft tissue and bone surrounding implants, meanwhile, are still not completely understood (34).

Interimplant anterior scalloped papilla: The alveolar bone crest serves as the basic guide for peri-implant mucosal height; nevertheless, the determinants of the development of interimplant papilla are complicated and cannot be entirely under the control of implant design characteristics or surgical treatments. Although in the morphology of tooth, contact point of the interdental area, and the quality and alignment of soft tissue fibres can all affect outlook of soft tissue, height and thickness of the bone. A significant barrier to the appearance and control of soft tissue around implants is the paucity of dento-gingivoalveolar circular, semi-circular, intergingival, transeptal, and interpapillary fibres. A key issue in dental implant aesthetics is the absence of interimplant papillae, which results in an interimplant black triangle (34).

Provisional phase: For optimum healing, the kind of temporary prosthesis utilised during the healing process is essential. The interim restoration's design has to take into account comprehensive diagnostic data and aim to cause the soft tissues as little discomfort and pressure as possible after surgery (35). A suitable interim restoration can offer helpful recommendations regarding the aesthetic appeal (18).

Conclusion

It is vital to know gingival biotype prior to immediate implant placement because they show various pathological reactions when exposed to inflammatory, traumatic, or surgical injuries. These various reactions dictate distinct treatments. Present day periodontal surgery techniques have the ability to increase soft tissue quality and hence improve the restoration environment. Therefore, by considering the gingival tissue biotype in the course of treatment planning, better periodontal management action plan can be developed, leading to more predictable treatment outcomes.

References

- 1. Abraham S, Deepak KT, Ambili R, Preeja C, Archana V. Gingival biotype and its clinical significance A review. Saudi J Dental Res. 2014; 5: 3-7.
- 2. Ochsenbein C, Ross S. A Reevaluation of Osseous Surgery. Dental Clinics of North America. 1969; 13: 87–102.
- Shah HK, Sharma S, Shrestha S. Gingival Biotype Classification, Assessment, and Clinical Importance: A Review. J Nepalese Society Periodontol Oral Implantol. 2021; 4: 83-88.
- Kao RT, Fagan MC, Conte GJ. Thick vs. thin gingival biotypes: a key determinant in treatment planning for dental implants. J Calif Dent Assoc. 2008; 36: 193-198.
- 5. Olsson M, Lindhe J. Periodontal characteristics in individuals with varying form of the upper central incisors. J Clin Periodontol .1991.
- 6. Anderegg CR, Metzler DG, Nicoll BK. Gingiva Thickness in Guided Tissue Regeneration and Associated Recession at Facial Furcation

Defects. J Periodontol .1995.

- 7. Kois JC. Predictable single tooth peri-implant esthetics: five diagnostic keys. Europe PMC. 2001; 22: 199-206.
- Romeo E, Lops D, Rossi A, Storelli S, Rozza R, Chiapasco M. Surgical and Prosthetic Management of Interproximal Region With Single-Implant Restorations: 1-Year Prospective Study. J Periodontol. 2008; 79: 1048-1055.
- 9. Sarma M, Shenoy N, Bhandary R. Gingival Biotype: A Secret for Esthetic Success. J Health Allied Sci. NU. 2022; 12: 13-17.
- 10. Palacci P, Nowzari H. Soft tissue enhancement around dental implants. Periodontol. 2008; 47: 113-132.
- 11.Katranji A, Misch K, Wang HL. Cortical bone thickness in dentate and edentulous human cadavers. J Periodontol. 2007; 78: 874-878.
- 12. Becker W, Ochsenbein C, Tibbetts L, Becker BE. Alveolar bone anatomic profiles as measured from dry skulls. Clinical ramifications. J Clin Periodontol. 1997; 24: 727-731.
- 13.Bengazi F, Wennström JL, Lekholm U. Recession of the soft tissue margin at oral implants. A 2-year longitudinal prospective study. Clin Oral Implants Res. 1996; 7: 303-310.
- 14. Esposito M, Ekestubbe A, Gröndahl K. Radiological evaluation of marginal bone loss at tooth surfaces facing single Brånemark implants. Clin Oral Implants Res. 1993; 4: 151-157.
- 15. Grunder U. Stability of the mucosal topography around singletooth implants and adjacent teeth: 1-year results. Int J Periodontics Restorative Dent. 2000; 20: 11-17.
- 16. Hsu ML, Chen FC, Kao HC, Cheng CK. Influence of off-axis loading of an anterior maxillary implant: a 3-dimensional finite element analysis. Int J Oral Maxillofac Implants. 2007; 22: 301-309.
- 17.Berglundh T, Lindhe J. Dimension of the periimplant mucosa. Biological width revisited. J Clin Periodontol. 1996; 23: 971-973.
- 18.Jemt T. Regeneration of gingival papillae after single-implant treatment. Int J Periodontics Restorative Dent. 1997; 17: 326-333.
- 19.Kan JYK, Rungcharassaeng K, Umezu K, Kois JC. Dimensions of periimplant mucosa: an evaluation of maxillary anterior single implants in humans. J Periodontol. 2003; 74: 557-562.
- 20. Davis NC. Smile design. Dent Clin North Am. 2007; 51: 299-318.
- 21.Katafuchi M, Matsuura T, Atsawasuwan P, Sato H, Yamauchi M. Biochemical characterization of collagen in alveolar mucosa and attached gingiva of pig. Connect Tissue Res. 2007; 48: 85-92.
- 22.Strub JR, Gaberthüel TW, Grunder U. The role of attached gingiva in the health of peri-implant tissue in dogs. 1. Clinical findings. Int J Periodontics Restorative Dent. 1991; 11: 317-333.
- 23.Denissen HW, Veldhuis AH, Waas AJV. Anatomic Considerations for Preventive Implantation. JOMI.1993; 8: 191-196.
- 24. Wennström JL, Lindhe J, Sinclair F, Thilander B. Some periodontal tissue reactions to orthodontic tooth movement in monkeys. J Clin Periodontol. 1987.
- 25. Wennström JL. Lack of association between width of attached gingiva and development of soft tissue recession. A 5-year longitudinal study. J Clin Periodontol. 1987; 14: 181-184.
- 26. Tettamanti S, Millen C, Gavric J, Buser D, Belser UC, Brägger U, et al. Esthetic Evaluation of Implant Crowns and Peri-Implant Soft Tissue in the Anterior Maxilla: Comparison and Reproducibility of Three Different Indices. Clin Implant Dentist Related Res. 2016; 18: 517-526.



- 27. Juodzbalys G, Wang HL. Esthetic index for anterior maxillary implantsupported restorations. J Periodontol. 2010; 81: 34-42.
- 28. Levine RA, Ganeles J, Kan J, Fava PL. 10 Keys for Successful Esthetic-Zone Single Immediate Implants: Importance of Biotype Conversion for Lasting Success. 2018; 39: 522-529.
- 29. Meng HW, Chien EY, Chien HH. Immediate Implant Placement and Provisionalization in the Esthetic Zone: A 6.5-Year Follow-Up and Literature Review. Case Rep Dent. 2021; 2021: 4290193.
- 30. Parkerson GR, Broadhead WE, Tse CK. Quality of life and functional health of primary care patients. J Clin Epidemiol. 1992; 45: 1303-1313.
- 31. Sullivan RM. Perspectives on esthetics in implant dentistry. Compend Contin Educ Dent. 2001; 22: 685-692.
- 32. Park LE. Appearance-based rejection sensitivity: implications for

mental and physical health, affect, and motivation. Pers Soc Psychol Bull. 2007; 33: 490-504.

- 33.Nowzari H, Botero JE, DeGiacomo M, Villacres MC, Rich SK. Microbiology and cytokine levels around healthy dental implants and teeth. Clin Implant Dent Relat Res. 2008; 10: 166-173.
- 34. Marques Filho JS, Gobara J, da Silva Salomao GV, Sumita LM, Shibli JA, Viana RG, et al. Cytokine Levels and Human Herpesviruses in Saliva from Clinical Periodontal Healthy Subjects with Peri-Implantitis: A Case-Control Study. Mediators Inflamm. 2018; 2018: 6020625.
- 35. Cho SC, Shetty S, Froum S, Elian N, Tarnow D. Fixed and removable provisional options for patients undergoing implant treatment. Compend Contin Educ Dent. 2007; 28: 604-608.